

NCERT Class XIIth Biology Revision Notes

Chapter 3 – Human Reproduction

Male and Female Reproductive Systems

- Human beings reproduce sexually and are viviparous.
- In humans, the reproductive phase starts after puberty.
- It involves:
 - Gametogenesis
 - Insemination
 - Fertilization
 - Implantation
 - Gestation
 - Parturition

The Male Reproductive System



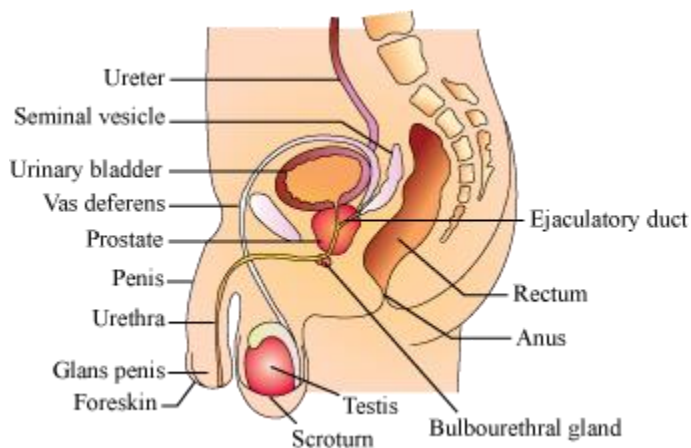

- It is located in the pelvic region.
- It consists of:
 - A pair of testes
 - Accessory glands and ducts
 - External genitalia

Testes

- Situated within the **scrotum**, which protects the testes and also helps in maintaining the temperature.
- Each testis is 4 to 5 cm in length, and 2 to 3 cm in width, and has about 250 compartments called **testicular lobules**.
- Testicular lobules have **seminiferous tubules** which are the sites of sperm formation.
- Seminiferous tubules are lined by two types of cells:
 - **Male germ cells** – They undergo meiosis to form sperms.
 - **Sertoli cells** – They provide nourishment to the germ cells.
- Region outside the seminiferous tubules is called the interstitial space, which contains **Leydig cells** (interstitial cells). The Leydig cells produce androgens.

Accessory Ducts and Glands

- Accessory ducts include:
 - Rete testis
 - Vasa efferentia
 - Epididymis
 - Vas deferens
- The seminiferous tubules open into the vasa efferentia through the **rete testis**.
- The vasa efferentia open into the **epididymis**, which leads to the **vas deferens**. The vas deferens opens into the urethra along with a duct from the seminal vesicle called the **ejaculatory duct**.

- The ejaculatory duct stores the sperms and transports them to the outside
- The urethra starts from the urinary bladder, extends through the penis and opens via the **urethral meatus**.
- Accessory glands include:
 - A pair of seminal vesicles
 - Prostate gland
 - A pair of bulbourethral glands
- The secretions of these glands make up the seminal plasma, and provide nutrition and a medium of motility to the sperms.

The Female Reproductive System



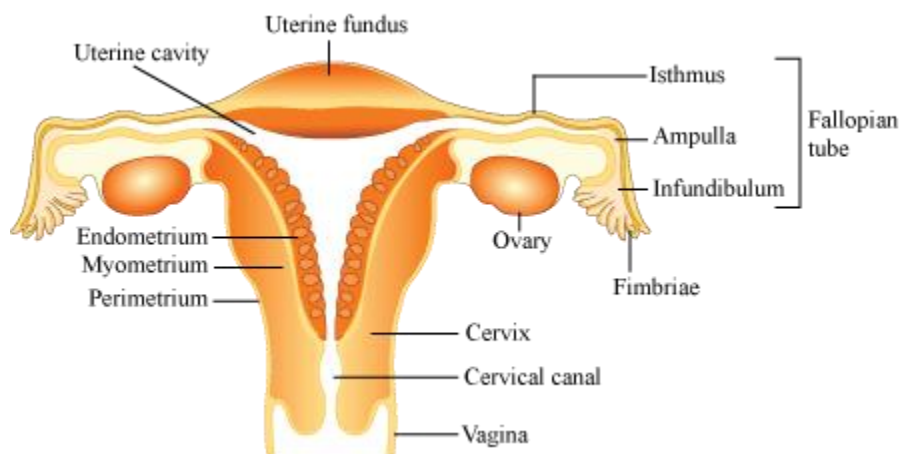

- It is located in the pelvic region:
- It includes:
 - A pair of ovaries
 - A pair of oviducts
 - Uterus
 - Cervix
 - Vagina

- External genitalia
- Mammary glands (not part of the reproductive system, but aids in child care)

Ovaries

- They are the primary female sex organs. They produce the ovum and other ovarian hormones.
- They are located in the lower abdomen, and are 2 to 4 cm in length.
- They are connected by ligaments to the pelvic walls and to the uterus.
- Each ovary is covered by epithelium, and contains the ovarian stroma.
- The ovarian stroma is made up of:
 - Peripheral cortex
 - Inner medulla

Oviducts

- They are also called **fallopian tubes**.
- They are 10 to 12 cm long, and extend from the ovary to the uterus.
- The part of each oviduct lying towards the ovary is funnel-shaped, and is called **infundibulum**. It has finger-like projections called **fimbriae**.
- The infundibulum leads to the ampulla, and then to the isthmus, which has a narrow lumen opening into the uterus.

Uterus

- It is also called **womb**, and is **pear shaped**.
- It is connected to the pelvic walls by ligaments.
- The uterine wall consists of:
 - External perimetrium
 - Middle myometrium
 - Internal endometrium, which lines the uterine cavity
- The endometrium undergoes changes during the menstrual cycle.

Cervix and Vagina

- The cervix connects the uterus to the vagina.
- The cervix and the vagina constitute the birth canal.

External Genitalia

- Consists of:
 - Mons pubis – Fatty tissue covered by skin and pubic hair
 - Labia majora – Extends from mons pubis and surrounds the vaginal opening
 - Labia minora – Fold of skin beneath the labia majora
 - Hymen – Partially covers the vaginal opening
 - Clitoris – Lies at the junction of labia minora

Mammary Glands

- Present in all female mammals
- It is **paired** and is **glandular**.
- Each breast contains 15 to 20 mammary lobes with **alveoli** which secrete milk.
- The alveoli open into the mammary tubules, which unite to

form a mammary duct.

- Many mammary ducts constitute the mammary ampulla, which is connected to the **lactiferous duct**.

Gametogenesis

The testis and ovary produce the male and female gametes respectively by gametogenesis (spermatogenesis in males and oogenesis in females).

Spermatogenesis



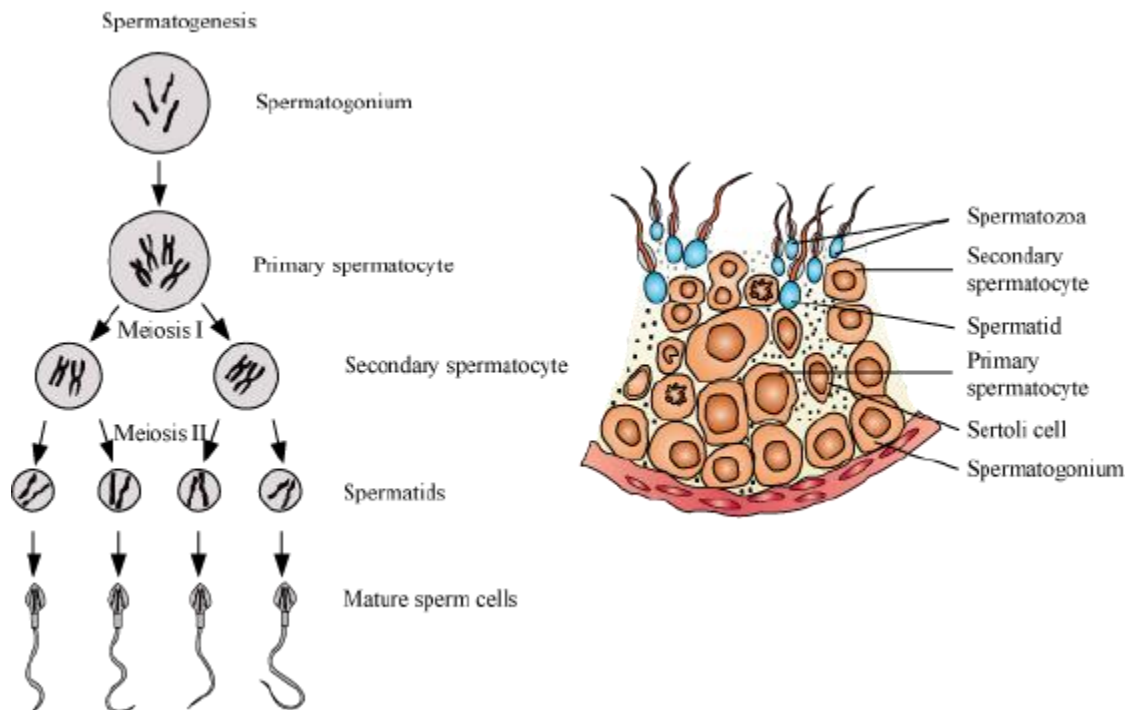

- In males, sperms are produced by the **spermatogonia** (immature germ cells), which are present in the inner walls of the seminiferous tubules.
- Spermatogonia increase in number by mitosis. These are diploid.
- Some of the spermatogonia called **primary spermatocytes** periodically undergo meiosis.

- After the first meiotic division, two haploid and equal **secondary spermatocytes** are formed.
- These further undergo meiosis to give rise to four haploid **spermatids**.
- These spermatids are converted into sperms by **spermiogenesis**.
- The sperm head gets embedded in the Sertoli cells after spermiogenesis and is released from the seminiferous tubules by **spermiation**.
- Spermatogenesis starts at puberty by the action of the gonadotropin releasing hormone (GnRH), which in turn causes the release of two gonadotropins called LuteinizingHormone (LH) and Follicle Stimulating Hormone (FSH).
- LH acts on Leydig cells and causes them to release androgens, which stimulate the process of spermatogenesiswhile the FSH acts on the Sertoli cells, which help in spermiogenesis.

Structure of a Sperm



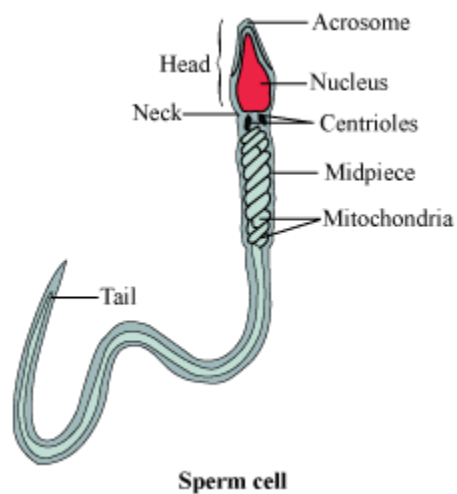

- A mature sperm consists of:
 - Head
 - Neck
 - Middle piece
 - Tail
- The whole sperm is enclosed in a plasma membrane.
- The head consists of a haploid nucleus and a cap-like **acrosome**, which contains enzymes that aid in fertilisation.
- The middle piece contains several mitochondria, which produce energy for the motility of the sperm.
- Sperms released by the seminiferous tubules are transported by the accessory ducts.
- Secretions of epididymis, vas deferens, seminal vesicles, and prostate are essential for maturation and motility of sperms.

Oogenesis



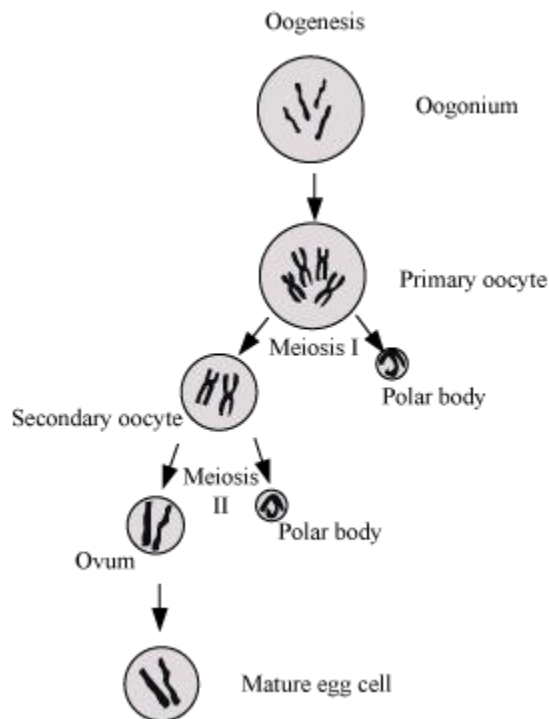

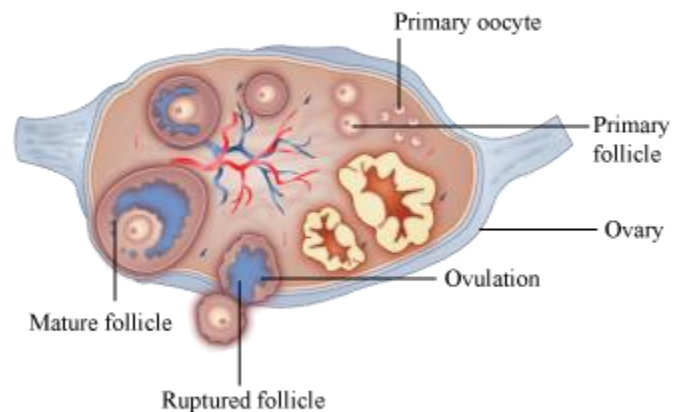

- The ovum is formed by the process of oogenesis.
- It starts during embryonic growth and millions of gametemother cells (**oogonia**) are formed in the foetal ovary.
- These cells undergo meiosis, but get temporarily arrested at the prophase and are called **primary oocytes**.
- Before reaching puberty, a large number of primary oocytes degenerate and the remaining ones get surrounded by layers of granulosa cells and new theca and are called **secondary follicles**.
- The secondary follicles are then converted into **tertiary follicles** that have characteristic fluid-filled cavity called antrum. At this stage, the primary oocyte present within the tertiary follicle completes meiosis, which results in the formation of haploid secondary oocyte and a tiny polar body.
- This tertiary follicle further changes into the **Graafian follicle**. The secondary oocyte is surrounded by the zona pellucida.
- Then the Graafian follicle ruptures to release the ovum by **ovulation**.

Menstrual Cycle & Fertilization



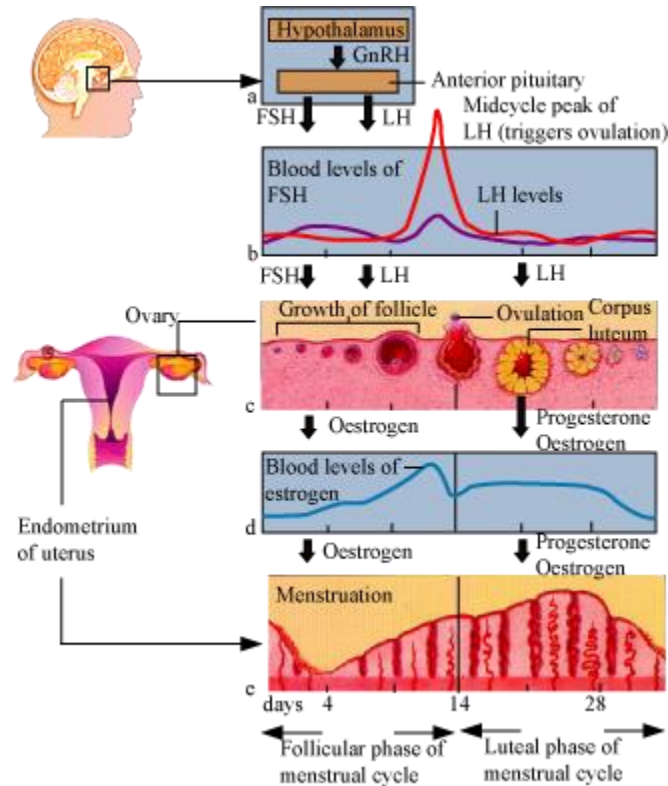

- Menstrual cycle is the reproductive cycle in all primates and begins at puberty (menarche).
- In human females, menstruation occurs once in 28 to 29 days. The cycle of events starting from one menstruation till the next one is called the **menstrual cycle**.
- During the middle of the menstrual cycle, one ovum is released (ovulation).
- The cycle starts with the **menstrual flow** (3 to 5 days), caused due to the breakdown of the endometrium of the uterus. Blood vessels in liquid state are discharged, but this occurs only when the ovum is not fertilised.
- It is followed by the **follicular phase**. In this phase, the primary follicles mature into the Graafian follicles. This causes the regeneration of the

endometrium.

These changes are brought about by ovarian and pituitary hormones. In this phase, the release of gonadotropins (LH and FSH) increases. This causes follicular growth and the growing follicles produce oestrogen.

- The LH and FSH are at their peak in the middle of the cycle (14th day), and cause the rupture of the Graafian follicles to release ovum. This phase is called the **ovulatory phase**.
- The remains of the Graafian follicles get converted into the corpus luteum, which secretes progesterone for the maintenance of the endometrium.
- In the absence of fertilisation, the corpus luteum degenerates, thereby causing the disintegration of the endometrium and the start of a new cycle.
- In humans, the menstrual cycle ceases to operate at the age of 50 years. This phase is known as the **menopause**.

Fertilisation and Implantation

- During coitus, the semen is released into the vagina, passes through the cervix of the uterus and reaches the ampullary-isthmic junction of the fallopian tube.
- The ovum is also released into the junction for fertilisation to occur.
- The process of fusion of the sperm and the ovum is known as fertilisation.
- During fertilisation, the sperm induces changes in the **zona pellucida** and blocks the entry of other sperms. This ensures that only one sperm fertilises an ovum.
- The enzymatic secretions of the acrosomes help the sperm

enter the cytoplasm of the ovum.

- This causes the completion of meiotic division of the secondary oocyte, resulting in the formation of a haploid ovum (ootid) and a secondary polar body.
- Then, the haploid sperm nucleus fuses with the haploid nucleus of the ovum to form a diploid **zygote**.
- Mitosis starts as the zygote moves through the isthmus of the oviduct (cleavage) and forms 2, 4, 8, 16 daughter cells called **blastomeres**.
- The 8–16 cell embryo is called a **morula**, which continues to divide to form the **blastocyst**. The morula moves further into the uterus.
- The cells in the blastocyst are arranged into an outer **trophoblast** and an **inner cell mass**.
- The trophoblast gets attached to the uterine endometrium, and the process is called implantation. This leads to pregnancy.
- The inner cell mass gets differentiated to form the embryo.

Pregnancy, Parturition and Lactation

Pregnancy

- After implantation, the trophoblast forms finger-like projections called chorionic villi, surrounded by the uterine tissue and maternal blood.
- The chorionic villi and the uterine tissue get integrated to form the **placenta**, which helps in supplying the developing embryo with oxygen and nutrients, and is also involved in

the removal of wastes.

- The placenta is connected to the embryo by the **umbilical cord**. The placenta acts as an endocrine gland, and produces the human chorionic gonadotropins, human placental lactogen, oestrogen, progesterone and relaxin (later stages of pregnancy).
- These hormones support foetal growth and help in the maintenance of pregnancy. Hormones like oestrogen, progesterone, cortisol, prolactin, etc., are increased severalfolds in the maternal blood.
- Immediately after implantation, the inner cell mass (embryo) gets differentiated into the ectoderm, mesoderm and endoderm, which give rise to the different tissues. This ability of the inner cell mass is due to the presence of multi-potent cells called **stem cells**.
- Most of the major organs are formed at the end of 12 weeks of pregnancy; during the 5th month, the limbs and body hair are formed; by the 24th week, the eyelids separate and eyelashes are formed. At the end of nine months, the foetus is fully formed.

Parturition and Lactation

- Human pregnancy has the duration of 9 months. This duration is called the **gestation period**.
- At the end of this period, vigorous uterine contractions lead to the delivery of the foetus. This process is called **parturition**.
- Parturition is a neuro-endocrine mechanism, and is started

by the signals from the developed foetus and the placenta, which produce the **foetal ejection reflex**.

- This causes the release of oxytocin from the pituitary, which causes stronger uterine contractions.
- This leads to the expulsion of the baby along with the placenta.
- During pregnancy, the mammary glands undergo differentiation, and milk is produced during the end of pregnancy.
- The milk produced during the first few days of lactation is known as **colostrums**. It contains several antibodies that aid the newborn to develop resistance.